

# Facial restructuring: Advanced techniques with PDO threads and hyaluronic acid

Karina Doro, BDs., Kendy Anny de Azevedo Werneck, MSc., Eduardo Picanço, MSc.

Collaborators MSc. Gabriel de Oliveira Cardoso Machado. Iolanda Chagas Roy

BR Academia Brasileira de Odontologia BR



## INTRODUCTION

Facial aging is an ongoing process that is composite, interrelated and three-dimensional. This process involves changes in bones, soft tissues and skin. Each anatomical layer undergoes its own aging process. It is a complex, multi-faceted process where a change in one layer often causes a cascade of changes in adjacent federations  $^{1,2}$ .

Facial soft-tissue repositioning has mainly been achieved through surgical face lifting, a complex and radical procedure that is stigmatized, associated socially risks (e.g., infection, necrosis, surgical hematomas, seromas, facial nerve injury, Figure 1 - Superficial temporal compartment: volume and size by age anesthetic scarring, reactions) unwanted downtime <sup>2</sup>.

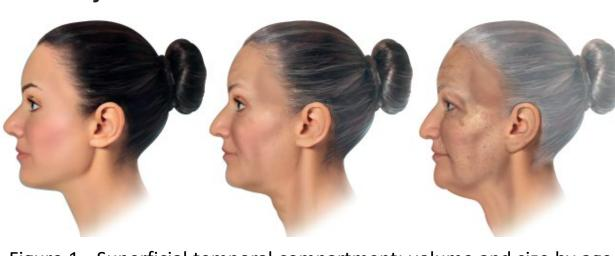

and group. Mean height increases from 2.9 cm to 12.2 cm with increasing age, and mean volume increases by 35.5% from the youngest to the oldest group 40. Reference 2

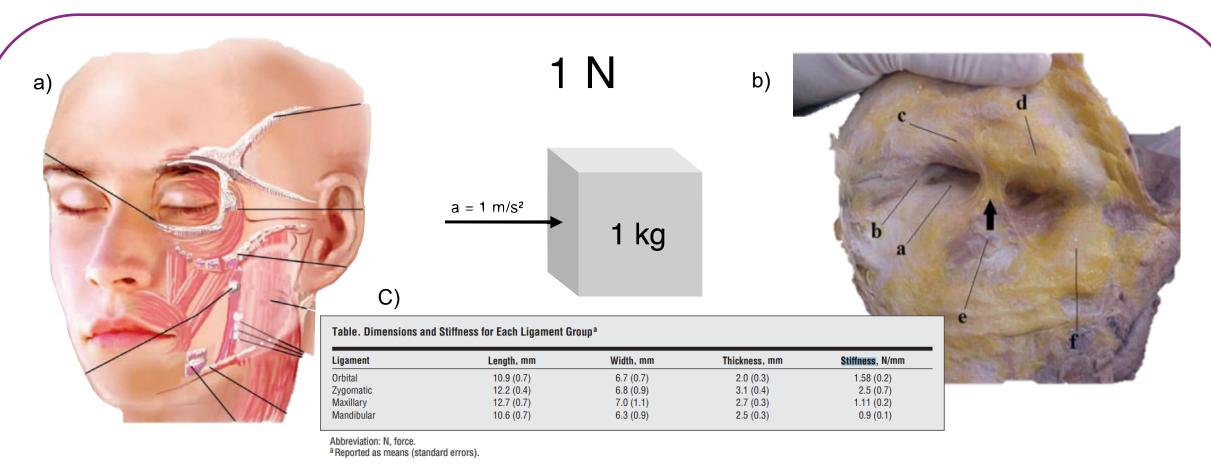

Figure 2 – How to choose the technique to be applied? A) Schematic drawing demonstrating the positioning of the retaining ligaments. B) Image of fresh cadaver demonstrating the placement of the zygotic ligament (black arrow) C)Demonstration of newton's forces table indicating ligament strengths. Modified from references 3 and 4.

## METHODS & MATERIAL

technique involves reverse implanting wires towards the areas with more rigid anchorage. This approach utilizes the tension from ligaments and nearby anatomical structures to achieve a repositioning that suits each individual's needs more effectively (Figure 3). The technique consists of three phases, adaptable based on each person's ptosis condition. The technique consists of three phases, adaptable based on each person's ptosis condition. The three

phases can be applied selectively as Figure 3 - Comparative image demonstrating the treatment phases in relation to the position of the retention ligaments. per the requirements.

First phase Second phase Third phase

#### Phases the reverse technique

phase Contemplates First anterotemporal region aiming to correct ptosis in the zygomatic region and reduce the tension of ptosis in the superficial temporolateral fat pad.

Second phase - Correction of ptosis in the nasolabial fat pad, middle cheek, medial cheek and the entire zygomatic region.

Third phase - Will reposition jowling and submandibular jow region

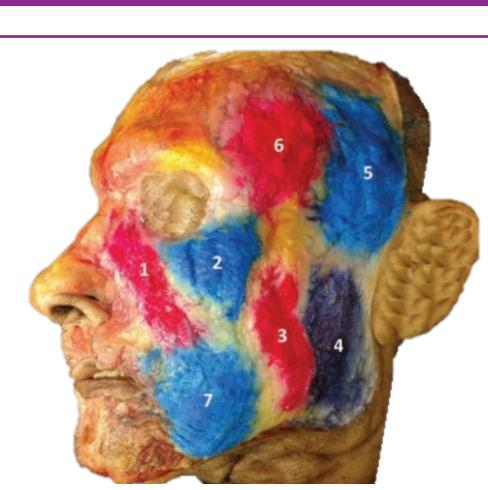

Figure 4 - Cadaveric of the left side of a face. The superficial (subcutaneous) fat compartments: superficial nasolabial (1, red dye), medial cheek (2, blue dye), middle cheek (3, red dye), lateral cheek (4, violet dye), superficial superior temporal (5, blue dye), superficial inferior temporal (6, red dye), and the jowl fat compartment (7, blue

#### How to choose yarn technology and quantity?

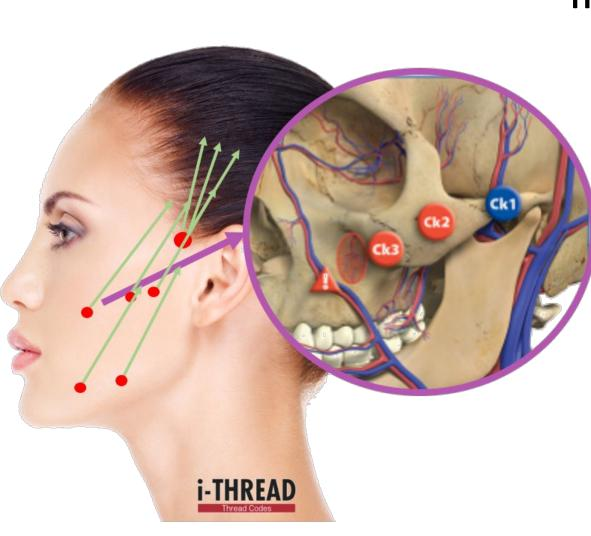

Figure 5 – Schematic drawing demonstrating the application points of the reverse THREADS code technique.

Understanding the weight and strength of the retention ligaments, we can predict the amount of wires and the technology to be used. For traction, there are two types of spike technologies on the market, molded and cut, which will differentiate the traction force. Molded wires have more strength and resistance (Newton) than cut wires. For the refinement of the lifting areas, we used the MDcodes technique with hyaluronic acid with high G-prime in supra periostial regions.

In this Study, we used threads manufactured by Hyundae Meditech Co., Ltd, I-THREAD (distributed by MedBeauty) along with hyaluronic acid E.P.T.Q 500 manufactured by Jetema Co., LTD (South Korea) (distributed by MedBeauty).

The technique was executed in a sterile environment. The initial step involved implanting PDO threads. Subsequently, hyaluronic acid was administered to the CK1, CK2, and CK3 areas (MDcod points), following a sequential order. Notably, manual traction was unnecessary, with a 15 seconds aspiration. The subsequent table provides details regarding the quantity and application areas of each product employed.

Material Material			
Product	Area	Conductor	Amount
Speculated cut PDO, 19G/100mm/160mm/USP0-0	First Phase	cannula 19G	06
Speculated cut PDO, 19G/100mm/160mm/USP0-0	Second Phase	cannula 19G	06
Speculated cut PDO, 19G/100mm/160mm/USP0-0	Third Phase	cannula 19G	04
E.P.T.Q 500	CK1	Needle 27G	0,5 ml
E.P.T.Q 500	CK2	Needle 27G	0,5 ml
E.P.T.Q 500	CK3	Needle 27G	0,5 ml
E.P.T.Q 300	Lips	Needle 30G	1ml

### **RESULTS**

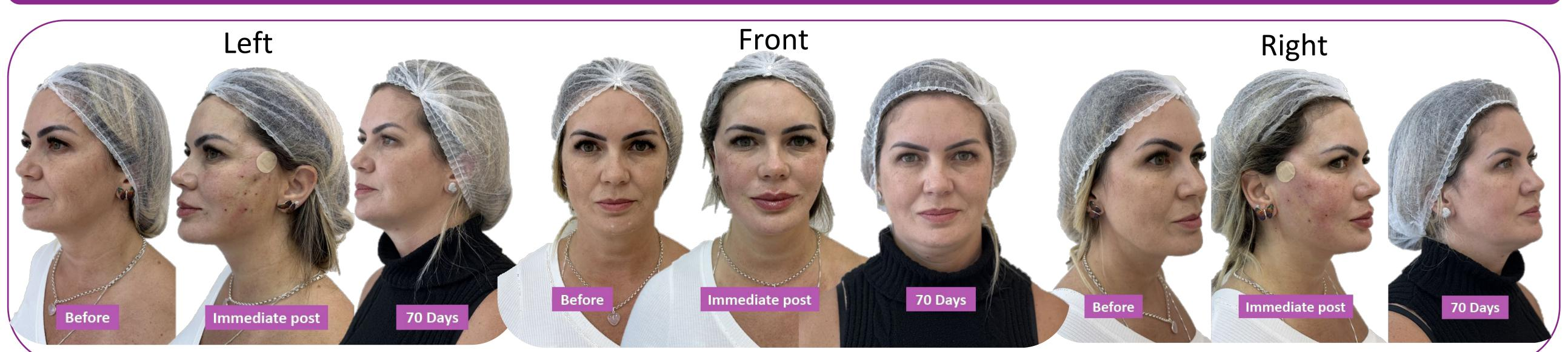

Figure 6 - Female patient, aged 45 years, practitioner of moderate physical activity (in weight gain phase)

## CONCLUSION

The application of hyaluronic acid at strategic points using the reverse anchoring technique identifies a better result, with less wrinkles in the region and greater patient satisfaction in the short and long term. Even with the patient's expressive weight gain we can still see positive results.

## Acknowledgment

This technique was a consensus produced by: Dr. Gabriel Machado, Dr. Iolanda Roy and Dr. Kendy Werneck. We are immensely grateful to the Drs. who were not present, for allowing the use of applied techniques. Ecclesiastes in 6.14 "A faithful friend is a powerful protection: whoever found him, discovered a treasure.".

## REFERENCES

- 1 Roxana Cobo, MD. Use of Polydioxanone Threads as an Alternative in Nonsurgical Procedures in Facial Rejuvenation. Facial Plast Surg 2020;36:447-452.
- 2 Arthur Swift, MD; Steven Liew, MD; Susan Weinkle, MD; Julie K. Garcia, PhD; and Michael B. Silberberg, MD, MBA. The Facial Aging Process From the "Inside Out". Editorial Decision date: September 22, 2020; online publish-ahead-of-print December 16, 2020.
- 3 Percy Rossell-Perry. Percy Paredes-Leandro. Anatomic Study of the Retaining Ligaments of the Face and Applications for Facial Rejuvenation DOI 10.1007/s00266-012-9995-x.
- 4 Mohammed Alghoul, Mark A Codner .Retaining ligaments of the face: review of anatomy and clinical
- applications. 2013 Aug 1;33(6):769-82. 5 – Schenck TL, Koban KC, Schlattau A, Frank K, Sykes JM, Targosinski S, Erlbacher K, Cotofana S. The Functional Anatomy of the Superficial Fat Compartments of the Face: A Detailed Imaging Study. Plastic and reconstructive surgery. 2018 Jun 1;141(6):1351-9.
- 6 Maurı´cio de Maio. MD CodesTM: A Methodological Approach to Facial Aesthetic Treatment with Injectable Hyaluronic Acid Fillers. Received: 31 October 2019 / Accepted: 30 April 2020 / Published online: 22 May 2020.